

ISSN 2378-7090 | Open Access

**REVIEW ARTICLE** 

Volume 4 - Issue 2 | DOI: http://dx.doi.org/10.16966/2378-7090.255

# Result of Free Flap Reconstruction and Dental Implant Rehabilitation in Patients with Advance Tumors of Maxillofacial Area

## Hamidreza Fathi<sup>1</sup>, Mohammad M Davudov<sup>2\*</sup>, Parisa Foroughiasl<sup>2</sup>, Chingiz R Rahimov<sup>2</sup> and Nigar N Sultanova<sup>2</sup>

<sup>1</sup>Department of Plastic, Reconstructive and Aesthetic Surgery, Tehran University of Medical Sciences, Tehran, Iran <sup>2</sup>Department of Oral and Maxillofacial Surgery, Azerbaijan Medical University, Baku, Azerbaijan

\*Corresponding author: Mohammad M Davudov, Department of Oral and Maxillofacial Surgery, Azerbaijan Medical University, Baku, Azerbaijan, Tel: 506258883; E-mail: mahammad\_davud@mail.ru

Received: 05 Apr, 2018 | Accepted: 23 Apr, 2018 | Published: 30 Apr, 2018

**Citation:** Fathi H, Davudov MM, Foroughiasl P, Rahimov RC, Sultanova NN (2018) Result of Free Flap Reconstruction and Dental Implant Rehabilitation in Patients with Advance Tumors of Maxillofacial Area. Int J Dent Oral Health 4(2): dx.doi. org/10.16966/2378-7090.255

**Copyright:** © 2018 Fathi H, et al. This is an open-access article distributed under the terms of the Creative Commons Attribution License, which permits unrestricted use, distribution, and reproduction in any medium, provided the original author and source are credited.

### Abstract

**Background:** In the recent years new techniques were developed in plastic surgery and especially in aesthetic craniofacial microsurgical reconstruction.

**Methods:** From 2009 to 2013 free-tissue transfer technique has performed in patients with craniofacial defects at the Cancer Institute, Tehran, Iran and the Surgical Hospital of Azerbaijan Medical University, Baku, Azerbaijan Due to the localization patients were classified. Patients were followed, complications recorded and illustrative cases selected for a retrospective cohort review.

**Results:** Selected patients' average age were 57 and 39 of them were female, 85 were male. Most of the surgical operations have performed due to the cancer defects (92.5 %) and mostly fibula was used as free-tissue transfer (in 38 cases). Success and complication rates were 96.7 % and 11.2 % respectively.

**Conclusion:** Nowadays there are many advanced surgical techniques to manage orofacial defects better.

**Keywords:** Head and neck surgery; Aesthetic surgery; Craniofacial microsurgery; Tissue reconstruction

### Introduction

Different tumor types may develop in head-neck region. In the past, to perform resection or reconstruction for these pathologies were impossible. But nowadays the operating microscopes, sophisticated imaging techniques, advanced surgical approaches; micro vascular composite tissue transplantation, interspecialty cooperation (e.g., neurosurgery, neuro-otology, radiation oncology, and medical oncology) and most of all experience give possibilities in difficult cases. Plastic surgeons develop themselves to head-neck-skull base surgeons.

Branches of aesthetic, craniofacial, and microsurgery were improved in the last decades. According to Fisher et al. aesthetic units are already combination of soft and hard tissue but not "skin deep". In the fact, hard tissue should be with soft tissue to create the unit. For the better result revisionary procedures should be performed.

### **Materials and Methods**

We collected data of patients with craniofacial defects which free-tissue transfer technique has performed from two centers which we noted above. Due to the localization patients were classified. Patients were followed, complications recorded and illustrative cases selected. : Selected patients' average age were 57 and 39 of them were female, 85 were male.

Etiologies included: cancer (95.2 percent), trauma (0.8percent), congenital defects (1.6 percent), and benign tumor (2.4 percent) (Figure 1).

Free-tissue transfers which we used in these patients: 38 fibula, 6 anterolateral thigh, 19 latissimus dorsi musculocutaneous flap, 12 latissimus dorsi muscle flap, 12 osteocutaneous radial, 16 fasciocutaneous, 14 rectus abdominis musculocutaneous, 6 rectus abdominis muscle, and 1 vastuslateralis flaps (Table 1).

Free-tissue transfers that we used included: 38 fibula, 6 anterolateral thigh, 19 latissimus dorsi musculocutaneous flap, 12 latissimus dorsi muscle flap,12 osteocutaneous radial, 16 fasciocutaneous, 14 rectus abdominis musculocutaneous, 6 rectus abdominis muscle, and 1 vastuslateralis flaps (Table 2).

# Results

Success and complication rates were 96.7 % and 11.2 % respectively. As secondary procedures fat injection, tissue

# 

International Journal of Dentistry and Oral Health Open Access Journal

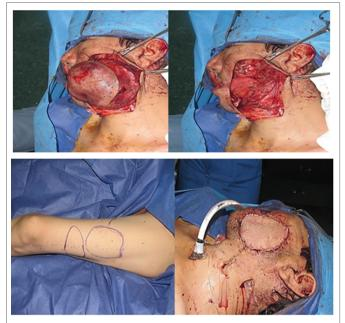

**Figure 1**: A 37 yrs male with history of recurrent dermatofibrosarcoma protuberance. The tumor resected with 3 centimeters margin. Then a double paddle anterolateral thigh free flap created which one paddle used for lining and another for coverage of the through and through defect.

#### Table 1: Etiologies of craniofacial surgery.

Table 2: Kind of transferred tissue.

Etiology	Percent %
Malignancy	95.2
Trauma	0.8
Congenital defects	1.6
Benign tumor	2.4

Transferred Tissue	Number of procedure
Fibula	38
Anterolateral thigh	6
Latissimus dorsi musculocutaneous flap	19
Latissimus dorsi muscle flap	12
Osteocutaneous Radial	12
Fasciocutaneous	16
Rectus abdominis musculocutaneous	14
Rectus abdominis muscle	6
Vastuslateralis flap	1

resuspension, and cutaneous flap excision have performed which were followed by full-thickness skin grafting or tissue rearrangement.

So, with combination of critical concepts we demonstrate success rates of patients (Figure 2).

Dental implants used to support orthopedic rehabilitation and routine reconstruction of subtotal defects of the mandible. In two patient's preoperative virtual computer simulation used to help performing single stage surgical treatment with immediate orthopedic rehabilitation. Preoperative stage procedures included 3D analysis of pathological and

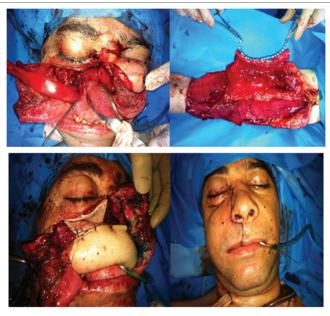

**Figure 2**: A 32 yrs male with history of SCC of maxilla. Post resection defect is a type 3b. Following creation of an osteocutaneous free fibula flap, the fibula bone sandwiched by the skin paddle and used for reconstruction for the palatal arch. The skin paddle used for repair of the bucal and oral lining.

donor sites, virtual simulation of tumor resection, localizing of the dental implants into fibula, virtual flap bending and transfer, virtual bending of fixing reconstruction plates, and fabrication of navigation templates and bridge prosthesis supported by dental implants. Then tumor resected, dental implants inserted into fibula and performed elevation of fibula osteocutaneous free flap, rigid fixation within recipient site and immediate loading by bridge orthopedic device. 10-month follow-up demonstrates acceptable functional and esthetic results. Radiologic examination showed suitable position and integration of dental implants. As a result we observed that we can achieve successful rehabilitation of the patients with extensive defects of the jaws via ablative tumor resection, dental implants insertion prior to flap elevation guided by navigation templates, further osteotomy, modelling of the flap according navigation template, flap transfer and rigid fixation within recipient site by prebended plates, with application of prefabricated prosthesis (Figure 3).

### Discussion

There is wide range of procedures in reconstructive maxillofacial surgery to repair soft or hard tissue defects of the maxillofacial region [1]. To repair of the jaw and mouth defects have challenges for the surgeon which is mostly indicated in patients with oral squamous cell carcinoma (SCC). Additionally reconstructive procedures used in defects due to benign tumors, trauma, osteoradionecrosis, infection, chronic non-union of bone, clefts, congenital deformities and old age [2,3]. Maxillofacial reconstructive surgery was developed by advanced antibiotics, improved diagnostic imaging and anesthesia [4]. In the last decades, maxillofacial reconstruction



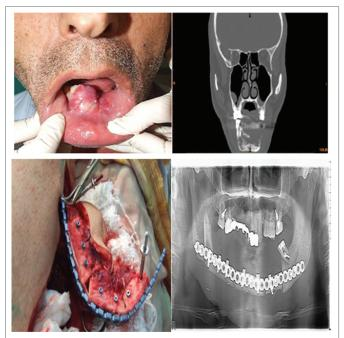

**Figure 3**: The patient with clear cell carcinoma of mandible. Mandible was resected and free fibula reconstruction was done with immediate dental implantation.

developed with improved bone technology, osseointegration and microsurgery and advanced dental prosthodontics. In here we can say that reconstructive surgeries aims are early wound closure and the restoration of form, cosmetics and function. And in this article you can see the role of modern methods in reconstruction and rehabilitation procedures with free tissue transfer, prosthodontics and dental implants [5,6].

In 1970s the craniofacial defects were repaired with soft tissue, and success rate at this method was nearly 60% [7]. Nowadays we can achieve better results with critical concepts in aesthetic craniofacial microsurgical reconstruction which are noted at below [8,9]:

- Knowledge on aesthetic units of face
- The size of defects
- Tissue requirements
- Bone and soft tissue support
- Soft tissue volume
- Timing
- Secondary revision

To perform the bone cuts and the bone shifts in osteotomies are already usual procedures. So, the term exposure by facial disassembly can fit better utterance [10]. The advantages of this concept include freedom from rigid boundaries and anatomic terms due to the development of modern methods of exposure which are newer and safer. By this method we can use 'as benefit' approach instead of 'as required' approach for patients [11,12]. By all of these new limits created and encountered. Although challenges remain, technologic developments in terms of advanced guidance systems, more punctual and effective radiation treatment, and new chemotherapeutic agents together with earlier diagnosis, improves the outlook for previously incurable conditions [13-16].

In the management of orofacial defects due to disorders such as neoplastic disease maxillofacial reconstruction has an important role [17]. The modern reconstructive techniques are discussed below. Free flap transfer, in the name of Vascularized Free Tissue Transfer (VFTT), now has gained wide acceptance in maxillofacial reconstruction [18-20]. In this procedure detaches from donor site with its blood and nerve supply and transfers to recipient site. In here estimated success rates changes between 90% and 94%. From such perspectives, as influences of postoperative radiation on the vascularized flap are less severity compared to the non-vascularized flap because of the transferred blood supply, VFTT is advantageous over non-vascularized transfer. Different donor sites used for VFTT due to the requirements [21].

# Conclusion

Although, there are some harmful functional and psychological effects on the patient due to the orofacial defects, nowadays there are many advanced surgical and prosthetic rehabilitation techniques to manage defects better.

Advanced integration of microsurgery, osseointegration and bone technology to orofacial reconstruction have resulted in more treatment modalities and increased success. Maxillaofacial reconstruction continue to develop by created new techniques and due to these its future seems so bright.

# **Conflict of interest**

The authors declare that they have no conflict of interest.

# References

- Mitchell DA (2014) An introduction to oral and maxillofacial surgery. CRC Press.
- Mukerji R, Mukerji G, McGurk M (2006) Mandibular fractures: Historical perspective. Br J Oral Maxillofac Surg 44: 222-228.
- Galán Gil S, Peñarrocha Diago M, Balaguer Martínez J, Marti Bowen E (2007) Rehabilitation of severely resorbed maxillae with zygomatic implants: an update. Med Oral Patol Oral Cir Bucal 12: 216-220.
- 4. Brown JS, Rogers SN, McNally DN, Boyle M (2000) A modified classification for the maxillectomy defect. Head Neck 22: 17-26.
- Esposito M, Grusovin MG, Coulthard P, Worthington HV (2006) The efficacy of various bone augmentation procedures for dental implants: a Cochrane systematic review of randomized controlled clinical trials. Int J Oral Maxillofac Implants 21: 696-710.
- van Steenberghe D, Lekholm U, Bolender C, Folmer T, Henry P, et al. (1990) The Applicability of Osseointegrated Oral Implants in the Rehabilitation of Partial Edentulism: A Prospective Multicenter Study on 558 Fixtures. Int J Oral Maxillofac Implants 5: 272-281.
- Schrag C, Chang YM, Tsai CY, Wei FC (2006) Complete rehabilitation of the mandible following segmental resection. J Surg Oncol 94: 538-545.
- 8. Burkey BB, Coleman Jr JR (1997) Current concepts in oromandibular reconstruction. Otolaryngol Clin North Am 30: 607-630.

- 9. Robb G (2004) Free-Flap Mandibular Reconstruction: A 10-Year Follow-up Study. Archives of Facial Plastic Surgery 6: 65-66.
- 10. Scher E, Holmes S (2003) Simplified transfer of intraoral bone grafts in ridge-augmentation procedures. Implant Dent 12: 113-115.
- 11. Frost D (1994) Osseointegrated implants: a comparative study of bone thickness in four vascularized bone flaps. British Journal of Oral and Maxillofacial Surgery 32: 129.
- 12. Paquette DW, Brodala N, Williams RC (2006) Risk factors for endosseous dental implant failure. Dent Clin North Am 50: 361-374.
- Ylikontiola L, Sundqvuist K, Sandor GKB, Tormala P, Ashammakhi N (2004) Self-reinforced bioresorbable poly-L/DL-lactide [SR-P (L/ DL) LA] 70/30 miniplates and miniscrews are reliable for fixation of anterior mandibular fractures: a pilot study. Oral Surg Oral Med Oral Pathol Oral Radiol Endod 97: 312-317.
- 14. Springer IN, Niehoff P, Acil Y, Marget M, Lange A, et al. (2008) BMP-2 and bFGF in an irradiated bone model. J Craniomaxillofac Surg 36: 210-217.
- Abukawa H, Papadaki M, Abulikemu M, Leaf J, Vacanti JP, et al. (2006) The engineering of craniofacial tissues in the laboratory: a

review of biomaterials for scaffolds and implant coatings. Dent Clin North Am 50: 205-216.

- 16. Wan DC, Nacamuli RP, Longaker MT (2006) Craniofacial bone tissue engineering. Dent Clin North Am 50: 175-190.
- Urken ML, Weinberg H, Vickery C, Buchbinder D, Lawson W, et al. (1991) Oromandibular reconstruction using microvascular composite free flaps: report of 71 cases and a new classification scheme for bony, soft-tissue, and neurologic defects. Arch Otolaryngol Head Neck Surg 117: 733-744.
- Leung ACF, Cheung LK (2003) Dental implants in reconstructed jaws: patients' evaluation of functional and quality-of-life outcomes. Int J Oral Maxillofac Implants 18: 127-134.
- Mehta RP, Deschler DG (2004) Mandibular reconstruction in 2004: an analysis of different techniques. Curr Opin Otolaryngol Head Neck Surg 12: 288-293.
- Hidalgo DA, Pusic AL (2002) Free-flap mandibular reconstruction: a 10-year follow-up study. Plast Reconstr Surg 110: 438-449.
- 21. Genden E, Haughey BH (1996) Mandibular reconstruction by vascularized free tissue transfer. Am J Otolaryngol 17: 219-227.